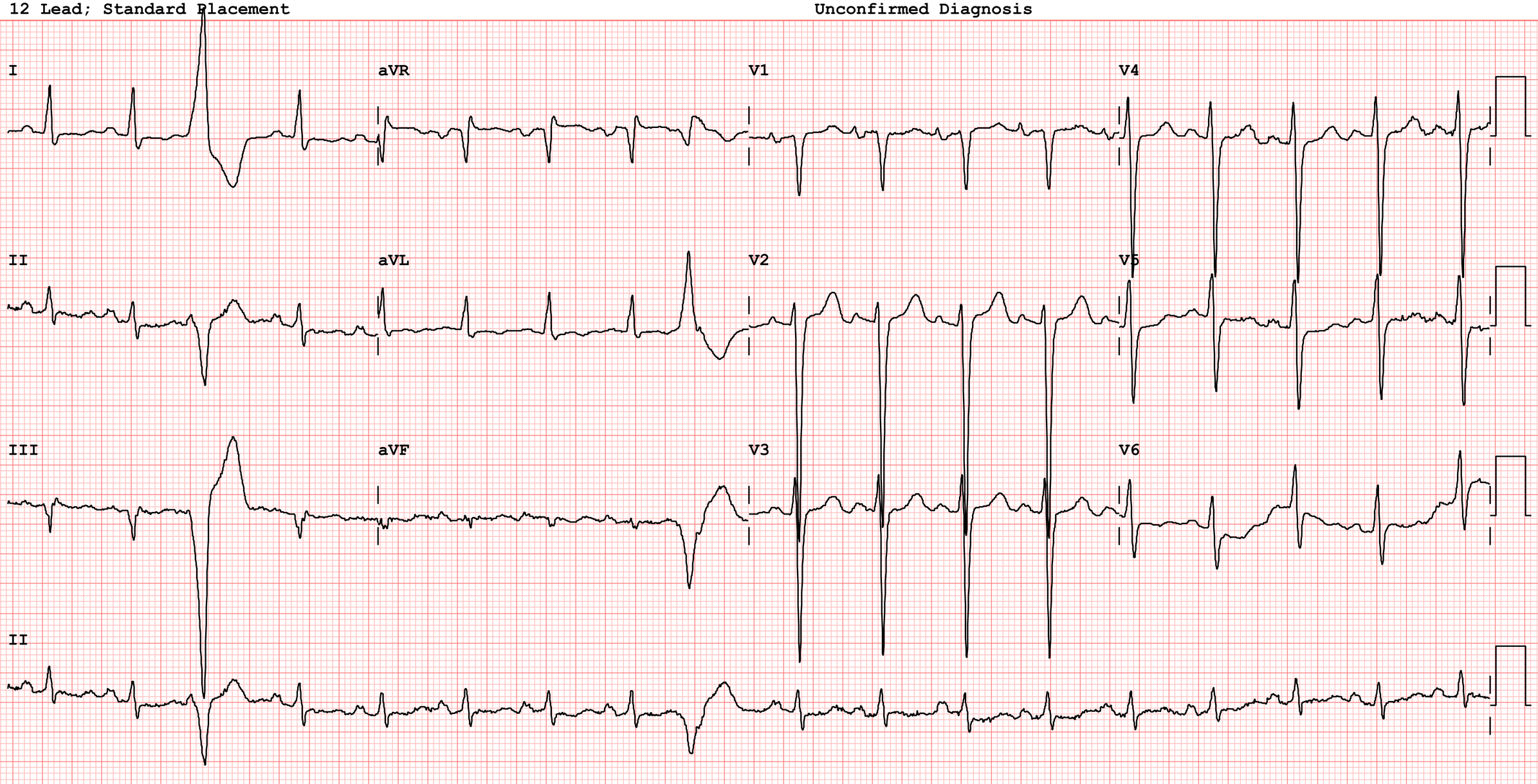
MD SAMIUDDIN 08/08/2024 10:52:42

50 Years Male SRINIVASA HEART CENTRE,HNK,WGL.

Rate	107	. SINUS TACHYCARDIA	rate> 99
RR	561	. MULTIFORM VENTRICULAR PREMATURE COMPLEXES	short R-R, variable morphology
PR	162	. PROBABLE LEFT ATRIAL ENLARGEMENT	P >50mS, <-0.10mV V1
QRSD	116	. LEFT VENTRICULAR HYPERTROPHY	multiple LVH criteria
QT	338	. INFERIOR INFARCT, OLD	Q >35mS, II III aVF
QTcB	451	. LATERAL LEADS ARE ALSO INVOLVED	lat Q or ST-T abnormalities
QTcF	410		
--AXIS--			
P	39		
QRS	-14		
T	138		

- ABNORMAL ECG -

12 Lead; Standard Placement Unconfirmed Diagnosis



Device: Speed: 25 mm/sec Limb: 10 mm/mV Chest: 10.0 mm/mV F 60~ 0.15-150 Hz 100B CL P?